ORIGINAL ARTICLE



Phase Ib study of anti-EGFR antibody (SCT200) in combination with anti-PD-1 antibody (SCT-I10A) for patients with RAS/BRAF wild-type metastatic colorectal cancer

Ming Bai¹*, Yao Lu¹*, Chunmei Shi², Jianwei Yang³, Wei Li⁴, Xianli Yin⁵, Chenghui Huang⁶, Lin Shen⁷, Liangzhi Xie⁸, Yi Ba^{1,9}

¹Department of GI Medical Oncology, Tianjin Medical University Cancer Institute & Hospital, National Clinical Research Center for Cancer, Key Laboratory of Cancer Prevention and Therapy, Tianjin, Tianjin's Clinical Research Center for Cancer, Tianjin Key Laboratory of Digestive Cancer, Tianjin 300060, China; ²Fujian Medical University Union Hospital, Fuzhou 350001, China; ³Fujian Provincial Cancer Hospital, Fuzhou 350014, China; ⁴Cancer Center, The First Hospital of Jilin University, Changchun 130021, China; ⁵Department of Medical Oncology Gastroenterology and Urology, Hunan Cancer Hospital, Affiliated Cancer Hospital of Xiangya School of Medicine, Central South University, Changsha 410013, China; ⁶Department of Oncology, The Third Xiangya Hospital, Central South University, Changsha 410013, China; ⁷Department of Gastrointestinal Oncology, Key Laboratory of Carcinogenesis and Translational Research (Ministry of Education/Beijing), Peking University Cancer Hospital and Institute, Beijing 100142, China; ⁸Beijing Engineering Research Center of Protein and Antibody, Sinocelltech Ltd., Beijing 100176, China; ⁹Department of Cancer Center, Peking Union Medical College Hospital, Chinese Academy of Medical Sciences, Beijing 100010, China

ABSTRACT Objective: This study evaluated the safety and efficacy of an anti-epidermal growth factor receptor (EGFR) antibody (SCT200) and an anti-programmed cell death 1 (PD-1) antibody (SCT-I10A) as third-line or subsequent therapies in patients with rat sarcoma viral oncogene (RAS)/v-raf murine sarcoma viral oncogene homolog B (BRAF) wild-type (wt) metastatic colorectal cancer (mCRC). Methods: We conducted a multicenter, open-label, phase Ib clinical trial. Patients with histologically confirmed RAS/BRAF wt mCRC with more than two lines of treatment were enrolled and treated with SCT-I10A and SCT200. The primary endpoints were the objective response rate (ORR) and safety. The secondary endpoints included disease control rate (DCR), progression-free survival (PFS), and overall survival (OS). Results: Twenty-one patients were enrolled in the study through January 28, 2023. The ORR was 28.57% and the DCR was 85.71% (18/21). The median PFS and OS were 4.14 and 12.84 months, respectively. The treatment-related adverse events (TRAEs) were tolerable. Moreover, compared with the monotherapy cohort from our previous phase I study evaluating SCT200 for RAS/BRAF wt mCRC in a third-line setting, no significant improvements in PFS and OS were observed in the combination group. Conclusions: SCT200 combined with SCT-I10A demonstrated promising efficacy in previously treated RAS/BRAF wt mCRC patients with an acceptable safety profile. Further head-to-head studies with larger sample sizes are needed to validate whether the efficacy and safety of combined anti-EGFR and anti-PD-1 therapy are superior to anti-EGFR monotherapy in the third-line setting. (Registration No. NCT04229537). **KEYWORDS** Colorectal cancer; SCT-I10A; SCT200; epidermal growth factor receptor; programmed cell death 1

*These authors contributed equally to this work. Correspondence to: Yi Ba E-mail: bayi@tjmuch.com ORCID ID: https://orcid.org/0000-0003-0255-4376 Received August 15, 2018; accepted November 22, 2023; published online December 23, 2023. Available at www.cancerbiomed.org ©2023 Cancer Biology & Medicine. Creative Commons Attribution-NonCommercial 4.0 International License

Introduction

Colorectal cancer (CRC) is one of the most prevalent malignancies worldwide, ranking third among all malignant tumors and the second most frequent cause of cancer-related death¹. Chemotherapy remains the major treatment option for metastatic colorectal cancer (mCRC) with a median overall survival (OS) of 16–23 months^{2,3}. The survival time of patients with mCRC has gradually improved in recent decades⁴. Targeted therapy has greatly improved patient survival. The addition of a targeted regimen with traditional chemotherapy has resulted in a median OS of 29–30 months in the first line⁵. However, for patients who have failed front-line treatment, the prognosis remains poor. Tyrosine kinase inhibitors (regorafenib and fruquinitinib) and oral chemotherapy drugs (TAS-102) are currently recommended as third-line therapies but the survival benefits are limited⁶⁻⁹.

The last decade has witnessed the explosive development of immune checkpoint inhibitor-based immunotherapies, such as programmed cell death 1 (PD-1)/programmed cell death 1 ligand 1 (PD-L1) inhibitors in cancer therapy. A satisfactory clinical response has been observed in mismatch repair deficiency (dMMR) or microsatellite instability-high (MSI-H) CRC patients¹⁰⁻¹², which account for only 5% of mCRC cases. For the remaining 95% of patients with mismatch repair proficiency (pMMR) or microsatellite stability (MSS), limited survival benefits were observed¹³, possibly due to the lack of immune infiltration and low tumor mutation burden (TMB)¹⁴. Several studies have identified a variety of factors, such as tumor immunogenicity, T cell function, PD-L1 expression, and the tumor microenvironment, as possible contributors to clinical responses during PD-1/PD-L1 blockade14,15. These findings provide valuable insight for the development of combinatorial strategies to enhance the efficacy of immunotherapy in patients with mCRC.

The epidermal growth factor receptor (EGFR) is an important therapeutic target for rat sarcoma viral oncogene (RAS)/v-raf murine sarcoma viral oncogene homolog B (BRAF) wild-type (wt) mCRC. The survival benefits of anti-EGFR monoclonal antibodies (mAbs) in patients with RAS/BRAF wt mCRC across all lines of treatment have been verified in phase III studies¹⁶⁻²¹; however, some patients develop resistance to anti-EGFR mAbs after 7-10 months of treatment. The molecular mechanisms underlying intrinsic or acquired resistance have been explored in RAS wt mCRC^{22,23}. During anti-EGFR therapy, cancer cells harboring RAS mutations undergo genetic selection and become dominant in the tumor tissues, leading to therapy resistance and disease progression²⁴. It has also been shown that discontinuation of anti-EGFR therapy partially restores the activity of RAS wt cells, indicating that anti-EGFR mAb rechallenge may be effective in patients developing acquired resistance²⁵. Therefore, anti-EGFR mAbs have a promising application in RAS/BRAF wt mCRC, including patients who develop resistance to previous anti-EGFR-based therapy.

Bai et al. Third-line SCT-I10A Plus SCT200 for mCRC

The EGFR signaling pathway is closely associated with the tumor immune microenvironment (TIM)^{26,27}. For example, the Fc region of cetuximab binds to the Fc receptor on natural killer (NK) cells, thereby mediating antibody-dependent cell-mediated cytotoxicity (ADCC) and inducing innate immunity²⁸. Blocking the EGFR pathway also modulates immune infiltration and activates antitumor activity of the immune system^{26,29}. Moreover, cetuximab contributes to the immunosuppressive tumor microenvironment by upregulating the expression of immune checkpoints and infiltration of Treg cells via negative feedback regulation. These findings provide a rationale for combining anti-EGFR reagents with immunotherapy³⁰. Anti-EGFR therapy increases the expression of major histocompatibility complex (MHC) class II molecules and the recruitment of T cells in the TIM, which promotes transformation of the TIM from a "cold" phenotype to a "hot" phenotype³¹. Therefore, anti-EGFR therapy may exert synergistic effects with immunotherapy. In fact, combining anti-EGFR targeted therapy with immunotherapy has shown great promise in pretreated RAS wt mCRC patients with good antitumor activity and manageable safety^{32,33}.

SCT200, a recombinant human EGFR monoclonal antibody, specifically binds to EGFR with low immunogenicity. Therefore, SCT200 is suitable for long-term clinical treatment. Notably, SCT200 exerts a significantly stronger ADCC effect *via* its specially designed Fc domain. SCT-I10A, a humanized mAb, restores the antitumor activity of T cells by blocking PD-1 binding to its ligand. In a preliminary clinical trial, SCT200 monotherapy demonstrated strong antitumor activity and controllable safety, with an objective response rate (ORR) of 30.4% and a disease control rate (DCR) of 69.6% in chemotherapy-refractory mCRC³⁴. Inspired by the breakthrough of anti-EGFR therapy plus immunotherapy in mCRC, we designed a phase Ib trial to evaluate the safety and efficacy of SCT-I10A in combination with SCT200 as a third-line or subsequent treatment in patients with mCRC.

Materials and methods

Study design

This was a multicenter, open, phase Ib clinical trial to evaluate the safety and efficacy of SCT-I10A combined with SCT200 as third-line or subsequent therapy in patients with mCRC (ClinicalTrials.gov identifier: No. NCT04229537). The primary endpoints of safety assessment were the incidence and severity of all adverse events (AEs), treatment emerged adverse events (TEAEs), treatment-related adverse events (TRAEs), immune-related adverse events (irAEs), and serious adverse events (SAEs). The primary endpoint of the efficacy assessment was the ORR according to the Response Evaluation Criteria in Solid Tumors (RECIST version 1.1). Secondary endpoints included DCR, duration of response (DOR), progression-free survival (PFS), OS, and immunogenicity.

This study was conducted in accordance with the Declaration of Helsinki and Good Clinical Practice guidelines. For prospective patients, the potential benefits and risks of the clinical trial were described in detail and informed consent was obtained. This study was approved by the Ethics Committee of each participating institute.

Patient eligibility

Patients who met the following inclusion criteria were included in this study: (1) histologically confirmed RAS/BRAF wt mCRC; (2) 18-75 years of age; (3) Eastern Cooperative Oncology Group performance status (ECOG PS) of 0 or 1; (4) refractory or intolerant to two or more chemotherapy regimens (fluorouracil, oxaliplatin, or irinotecan); (5) optimal partial response (PR) if treated with anti-EGFR therapy previously; (6) at least one measurable lesion according to RECIST version 1.1; (7) full organ and bone marrow function [absolute neutrophil count $\ge 1.5 \times 10^9$ /L; platelet count $\ge 100 \times 10^9$ /L; hemoglobin \ge 90 g/L or 5.59 mmol/L; plasma creatinine \le 1.5 \times upper limit normal (ULN) or creatinine clearance rate \geq 60 mL/min; alanine aminotransferase (ALT) and aspartate aminotransferase (AST) $\leq 3 \times$ ULN; if there was liver metastasis, ALT and AST \leq 5 \times ULN, total bilirubin \leq 1.5 \times ULN; if direct bilirubin > $1.5 \times ULN$, ALT and AST $\leq 1.5 \times ULN$]; and (8) expected survival time > 3 months.

The exclusion criteria were as follows: (1) allergic to SCI-I10A or SCT200; (2) the last treatment regimen before enrollment contained anti-EGFR drugs; (3) previously received anti-PD-1/PD-L1 therapy; (4) active autoimmune diseases or a history of autoimmune diseases; and (5) diagnosed with other malignancies within 5 years, except effectively treated basal cell carcinoma of the skin, squamous cell carcinoma of the skin, and effectively resected cervical or breast cancer.

Procedures

Patients who met the inclusion criteria after screening were enrolled in this study and administered SCT200 plus SCT-I10A.

SCT-I10A was administered *via* an intravenous infusion at a dose of 200 mg once every 3 weeks, whereas SCT200 was administered *via* an intravenous infusion at 6.0 mg/kg once a week for 12 weeks, followed by 8.0 mg/kg once every 2 weeks. Patients continued to receive investigational drugs until progressive disease (PD), intolerable toxicity, new antitumor therapy, or a deliberate decision by patients or investigators to terminate treatment, death, or lost to follow-up. For patients with PD according to RECIST v1.1, if the clinical symptoms were stable, medication was continued if judged to be clinically beneficial at the discretion of the researcher and with patient consent. The duration of treatment with medication was \leq 2 years.

Assessment

Enhanced computed tomography (CT) or magnetic resonance imaging (MRI) was used for antitumor response evaluation. A baseline tumor assessment was performed within 28 days prior to the initial treatment. Subsequent evaluations of the antitumor response were performed every 6 weeks from the initial administration until disease progression whether or not a delay in the treatment cycle occurred. Patients who achieved initial disease remission, including a complete response (CR) or PR, underwent imaging examinations 4-8 weeks after the initial tumor evaluation for further confirmation. Patients who received at least one treatment cycle were included in the safety analysis. Safety evaluations were performed every 6 weeks from the first administration of medications. Immunogenicity was defined as the number and percentage of patients who tested positive for anti-drug antibodies (ADAs) against SCT-I10A or SCT200. Blood samples were collected within 7 days before the initial administration, at week 7 (\pm 3 days), every 12 weeks starting at week 7 (\pm 3 days), and at the end of treatment visits. The expression of PD-L1 was assessed using the PD-L1 immunohistochemistry 22C3 pharmDx assay (Agilent Technologies, Carpinteria, CA, USA).

SCT200 monotherapy cohort

The safety, tolerability, and efficacy of SCT200 monotherapy in patients with KRAS/NRAS/BRAF wt mCRC were previously investigated in a phase I clinical trial (ClinicalTrials.gov identifier: No. NCT02211443). The patients and methods of the SCT200 monotherapy cohort were elucidated in a previously published article³⁴. The efficacy and safety data were collected from a dose-expansion cohort.

Statistical analysis

The primary analysis was performed after the last patient completed at least two efficacy assessments. Data from the different centers that participated in this clinical trial were included in the final analysis. Demographic and baseline characteristics were described using corresponding statistics based on the data type. The Kaplan-Meier method was used to evaluate the OS, PFS, and DOR median and 95% confidence interval (CI), and survival curves were drawn. The ORR and DCR are summarized descriptively. Descriptive statistics were used to summarize the main safety data, including the incidence of AEs, TEAEs, TRAEs, irAEs, and SAEs. Statistical analyses were performed using SAS 9.4 software.

Results

Baseline characteristics

A total of 30 patients were screened between August 2020 and September 2022. Twenty-one patients met the inclusion criteria and were enrolled (Figure 1). The baseline characteristics of the enrolled patients are summarized in Table 1. The median patient age was 58 years (range, 32-70 years), 52.4% (11/21) were male, and 28.6% (6/21) had an ECOG PS of 0. Sixteen patients had primary tumors located on the left side or rectum and five patients had primary tumors located on the right half of the colon. Six patients had tumors in more than three metastatic organs. Although data regarding PD-L1 expression were not required per the inclusion criteria, all patients were tested for PD-L1 expression. All patients (21/21) had a PD-L1 combined positive score (CPS) < 10 or a PD-L1 tumor proportion score (TPS) < 1%; 4 patients [4/21 (19%)] had a PD-L1 CPS \geq 1. No MSI-H or dMMR types were detected in any of the enrolled patients. Four patients (19%) had already received at least 5 rounds of previous therapy. Seven patients (33.3%) had been previously treated with cetuximab, and the time between the end of anti-EGFR treatment and the start of this clinical trial was \geq 6 months in these patients. The median duration of follow-up was 27.1 months, and the median number of treatment cycles was 18.1 for SCT-I10A and 18.0 for SCT200.

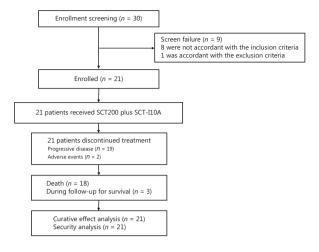

Figure 1 Flowchart of the trial design.

Antitumor activity

Twenty-one patients were eligible and assessed for efficacy endpoints (**Table 2**). Among these patients, 6 achieved PR with no CR observed and the ORR was 28.57%. Stable disease (SD) was achieved in 12 patients with a DCR of 85.71% (18/21). The median OS was 12.84 months (95% CI, 6.64–16.06 months) and the 12-month OS rate was 57.10%. The median PFS was 4.14 months (95% CI, 2.73–5.45 months) and the 6-month PFS rate was 16.71%. The median DOR was 2.87 months [95% CI, 1.54 months (not reached)].

We grouped patients according to their clinical characteristics and analyzed the efficacy of the SCT200 plus SCT-I10A regimen (**Supplementary Table S1**). The clinical benefits of SCT200 plus SCT-I10A have also been observed in patients who have received at least 5 rounds of previous therapies. Although the ORR was slightly higher in patients with liver metastasis than in those without, the OS was longer in patients with no liver metastasis. Notably, patients who previously received cetuximab experienced lower clinical benefits than those who did not.

Safety

For the safety evaluation, we summarized the grade and impact of AEs (**Supplementary Table S2**). All patients in this study had TEAEs and TRAEs. Treatment suspension was required in five patients, which was attributed to SCT-I10A-associated TRAEs, and one patient discontinued medication because of a TRAE (hypophysitis) related to SCT-I10A. Nine patients

Cancer Biol Med Vol xx, No x Month 2023

 Table 1
 Baseline characteristics of patients with colorectal cancer

Characteristic	Patients ($n = 21$)	
Age		
Median age (years, range)	58 (32, 70)	
< 65, <i>n</i> (%)	14 (66.7)	
≥ 65, <i>n</i> (%)	7 (33.3)	
Gender, <i>n</i> (%)		
Male	11 (52.4)	
Female	10 (47.6)	
ECOG PS, <i>n</i> (%)		
0	6 (28.6)	
1	15 (71.4)	
Location of the primary tumor, <i>n</i> (%)		
Left-side colon or rectum	16 (76.2)	
Right-side colon	5 (23.8)	
Number of organs with metastases, <i>n</i> (%)		
0	0	
1	7 (33.3)	
2	8 (38.1)	
≥ 3	6 (28.6)	
Expression of PD-L1, <i>n</i> (%)		
CPS < 1	17 (81.0)	
1 ≤ CPS < 10	4 (19.0)	
$CPS \ge 10$	0	
TPS < 1%	21 (100.0)	
TPS ≥ 1%	0	
Treatment lines, n (%)		
3L	12 (57.1)	
4L	5 (23.8)	
≥ 5L	4 (19.0)	
Previous cetuximab therapy, n (%)		
Yes	7 (33.3)	
No	14 (66.7)	

n, number; ECOG PS, Eastern Cooperative Oncology Group performance status; PD-L1, programmed cell death ligand 1; CPS, combined positive score; TPS, tumor proportion score.

experienced drug interruption due to SCT200-associated TRAEs, and one patient discontinued medication because of a TRAE related to SCT200 (acne-like dermatitis).

 Table 2
 Efficacy endpoints of SCT200 plus SCT-I10A cohort and

 SCT200 cohort
 SCT200 cohort

Characteristic	SCT200 + SCT-I10A	
Number of patients	21	
Best tumor response, n (%)		
PR, <i>n</i> (%)	6 (28.57)	
SD, n (%)	12 (57.14)	
PD, <i>n</i> (%)	3 (14.29)	
ORR, <i>n</i> (%)	6 (28.57)	
DCR, <i>n</i> (%)	18 (85.71)	
OS, median (95% CI), months	12.84 (6.64, 16.06)	
PFS, median (95% CI), months	4.14 (2.73, 5.45)	
DOR, median (95% CI), months	2.87 (1.54, NA)	

n, number; PR, partial response; SD, stable disease; PD, progressive disease; ORR, objective response rate; DCR, disease control rate; PFS, progression-free survival; OS, overall survival; DOR, duration of response; NA, not available.

TRAEs were reported in all patients; however, most of the events were grade 1 or 2 and manageable, thus posing no significant safety concerns. The most common TRAEs were hypomagnesemia [16/21 (76.2%)], rash [10/21 (47.6%)], acneiform dermatitis [9/21 (42.9%)], proteinuria [8/21 (38.1%)], elevated blood alkaline phosphatase levels [4/21 (19%)], and hyperthyroidism [4/21 (19%)]. Grade 3 or 4 TRAEs, occurring in 52.4% (11/21) of the patients, were mainly hypomagnesemia [7/21 (33.3%)], rashes [2/21 (9.5%)], acneiform dermatitis [2/21 (9.5%)], increased creatine phosphokinase [1/21 (4.8%)], increased myoglobin levels [1/21 (4.8%)], and skin infection [1/21 (4.8%)]. No grade 5 TRAEs were observed during treatment (**Table 3**).

Immunogenicity

The immunogenicity of SCT-I10A and SCT200 was evaluated in 21 patients. Preliminary results showed that 1 patient (4.8%) was positive for anti-SCT-I10A antibodies at baseline, although additional verification was needed. All patients tested negative for anti-SCT-I10A antibodies during treatment and anti-SCT200 antibodies at baseline and during treatment.

Table 3 Summary of any-grade TRAEs occurring in ≥ 5% of patients and all TRAEs of grade 3 or 4

Adverse event	Any grade	Grade 1 or 2	Grade 3 or 4
	n (%)	n (%)	n (%)
All	21 (100.0)	21 (100.0)	11 (52.4)
Hypomagnesemia	16 (76.2)	11 (52.4)	7 (33.3)
Rash	10 (47.6)	8 (38.1)	2 (9.5)
Acneiform dermatitis	9 (42.9)	8 (38.1)	2 (9.5)
Proteinuria	8 (38.1)	8 (38.1)	0
Increased blood alkaline phosphatase	4 (19.0)	4 (19.0)	0
Hyperthyroidism	4 (19.0)	4 (19.0)	0
Paronychia	3 (14.3)	3 (14.3)	0
Increased aspartate transferase	2 (9.5)	2 (9.5)	0
Increased alanine transferase	2 (9.5)	2 (9.5)	0
Hyperthyroidism	2 (9.5)	2 (9.5)	0
Hypothyroidism	2 (9.5)	2 (9.5)	0
Cough	2 (9.5)	2 (9.5)	0
Immune-mediated dermatitis	1 (4.8)	0	1 (4.8)
Atopic dermatitis	1 (4.8)	0	1 (4.8)
Hypokalemia	1 (4.8)	0	1 (4.8)
Increased creatine phosphokinase	1 (4.8)	0	1 (4.8)
Increased myoglobin levels	1 (4.8)	0	1 (4.8)
Skin infection	1 (4.8)	0	1 (4.8)

n, number.

SCT200 plus SCT-I10A cohort vs. SCT200 monotherapy cohort

We previously conducted a single-arm, phase I study to evaluate the efficacy and safety of SCT200 monotherapy as a thirdline therapy for patients with mCRC. Twenty-five patients were included in the dose-expansion cohort and a clinical efficacy evaluation was performed. In this study we provided the survival and safety data of the aforementioned monotherapy cohort treated with a combination of SCT200 and SCT-I10A to provide a preliminary exploration of survival improvement after the addition of SCT-I10A. The baseline characteristics of the two cohorts are summarized in **Supplementary Table S3**.

The median OS (12.84 months vs. 20.16 months), median PFS (4.14 months vs. 5.22 months), and median DOR (2.87 months vs. 3.91 months) in the combination treatment

cohort were not superior to the SCT200 monotherapy cohort (Figure 2A-C). Survival curves demonstrated no significant differences between patients with liver metastases and patients with lung metastases (Figure 2D, E). As mentioned above patients previously treated with cetuximab had a shorter median OS than patients without previous cetuximab treatment (Figure 2F). Surprisingly, when compared to the ORR [64.00% (16/25)] and DCR [92.00% (23/25)] of the SCT200 monotherapy cohort, the response rate of the combination group was slightly worse (ORR, 28.57%; DCR, 85.71%). In the SCT200 plus SCT-I10A cohort in this study, 11 (52.38%) patients experienced a reduction in tumor shrinkage from baseline, whereas in the previous monotherapy cohort, 22 (88.00%) patients showed tumor regression. Moreover, 6 responders (28.57%) in the combination cohort and 16 (64.00%) in the monotherapy cohort had tumor regression > 30% (Figure 3).

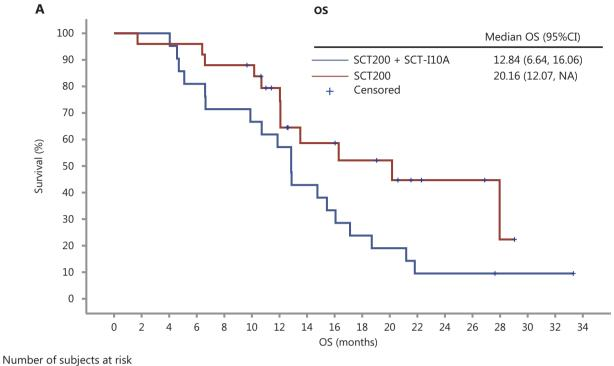

SCT200 + SCT-110A cohort 21 21 21 21 21 21 18 17 15 15 15 14 13 12 9 9 8 7 6 5 4 4 4 2 2 2 2 2 2 1 1 1 1 1 1 1 1 0 SCT200 cohort 25 25 24 24 24 24 24 24 22 22 21 18 16 11 10 10 10 8 8 8 7 5 4 3 3 3 2 1 1 0

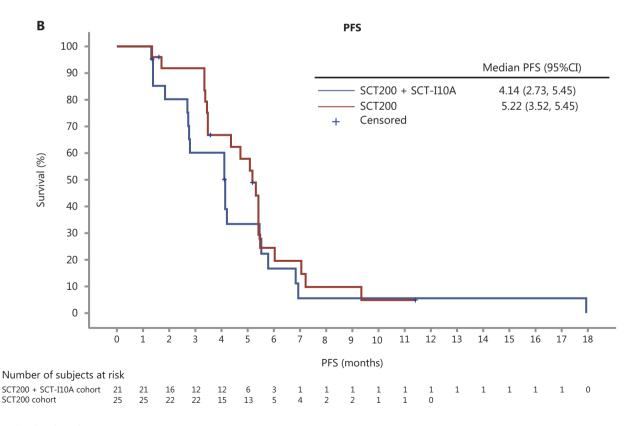

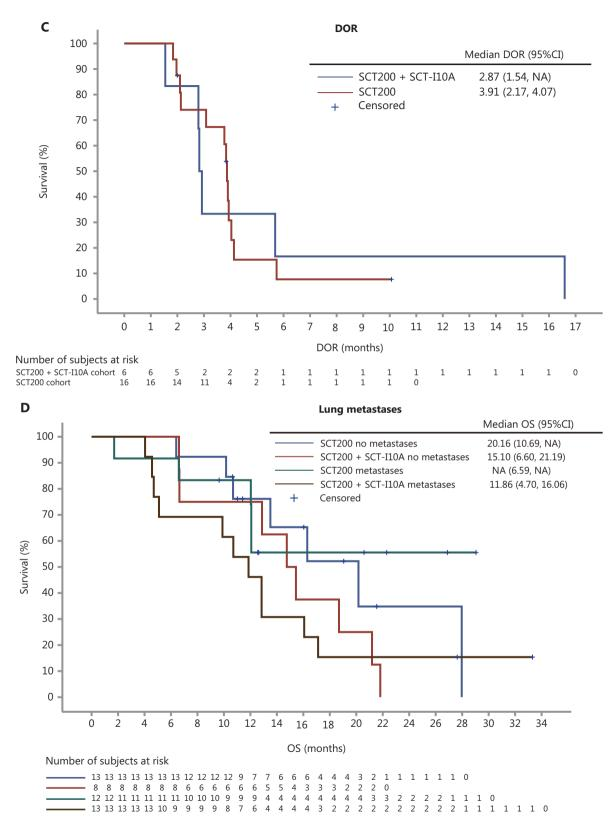

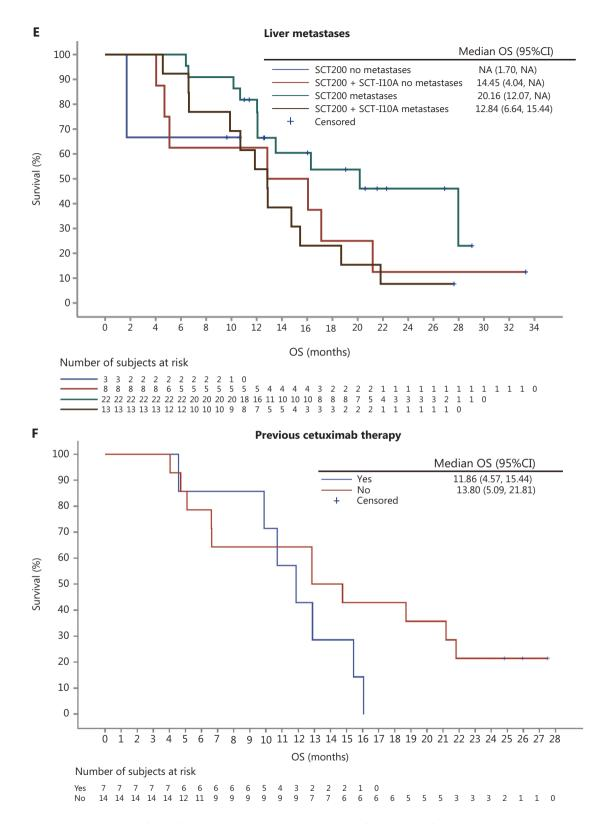

Figure 2 (A) Kaplan-Meier plots of overall survival (OS); (B) Kaplan-Meier plots of progression-free survival (PFS); (C) Kaplan-Meier plots of duration of response (DOR); (D) Kaplan-Meier plots of OS according to the presence of lung metastases; (E) Kaplan-Meier plots of OS according to the presence of previous cetuximab therapy in SCT200 plus SCT-I10A cohort.

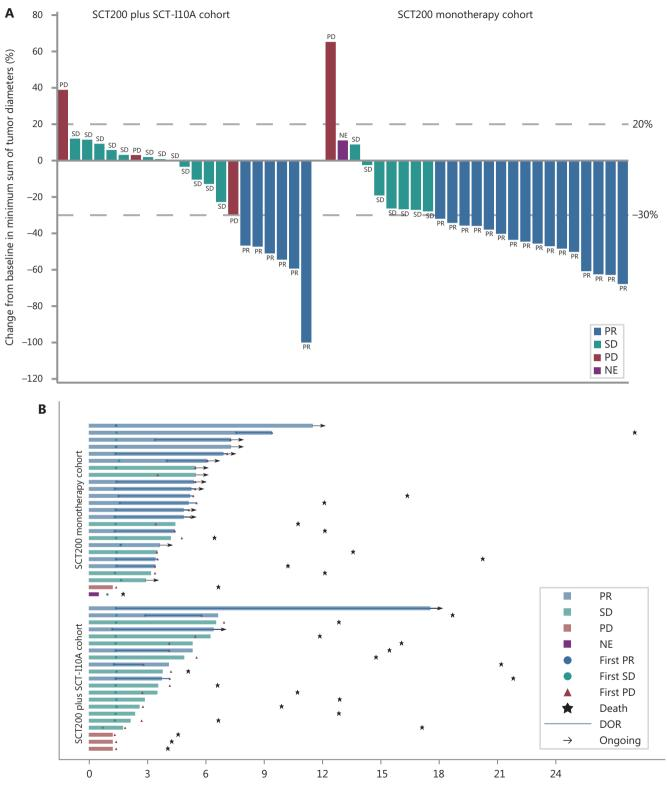

Time since treatment initiation (months)

Figure 3 Continued

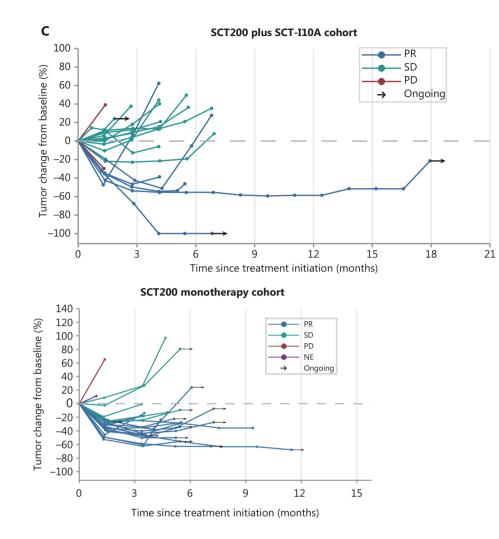

Figure 3 Records of responses and time during treatment (A), best percentage change in sum of diameters of target lesions from baseline according to RECIST (B), and longitudinal change in RECIST percentage from baseline (C) in the efficacy analysis set of SCT-I10A plus SCT200 cohort and SCT200 monotherapy cohort. (PR, partial response; SD, stable disease; PD, progressive disease; DOR, duration of response).

The safety analysis included 21 patients in the SCT200 plus SCT-I10A cohort and 25 in the SCT200 monotherapy cohort (**Supplementary Table S4**). The total incidence of TRAEs was similar between the two cohorts, with more grade 3 or 4 TRAEs observed in the combination treatment cohort. The incidence of hypophosphatemia and acneiform dermatitis was higher in the SCT200 monotherapy cohort, and the incidence of rashes and increased blood alkaline phosphatase levels were higher in the SCT200 plus SCT-I10A cohort.

Discussion

In this study we conducted an initial evaluation of the safety and clinical efficacy of combinational anti-EGFR mAb SCT200 with the anti-PD-1 inhibitor, SCT-I10A, in patients with mCRC who received two or more lines of systematic anti-cancer treatments. The results suggested that such combined treatment confers a favorable safety profile with clinical antitumor activity (ORR, 28.57%; median PFS, 4.14 months; median OS, 12.84 months), providing a promising third-line treatment option for patients with refractory mCRC.

Immunotherapy and targeted therapy have revolutionized the landscape of cancer treatment. During the last few decades, anti-VEGF- and anti-EGFR-based targeted therapy, and immune checkpoint inhibitor (ICI)-based immunotherapy have brought great survival benefits to patients with specific mCRC. Simultaneously, some small molecule inhibitor drugs are gradually being developed³⁵. However, for patients that failed previous treatment, clinical efficacy of the current third- or latter-line regimen (regorafenib, fruquintinib, and TAS-102) was limited, with a median OS of 6.4-9.3 months, a median PFS of 1.9-3.7 months, and an ORR of 1%-4.7%. Investigators are now exploring combined strategies of targeted, immune, and traditional chemotherapies for better disease control. Basic research has revealed that some targeted drugs can exert immunomodulatory effects, indicating that combining targeted and immune therapies may induce a synergistic effect³⁶. A combination of anti-EGFR-targeted drugs with ICIs is one possible approach. The AVETUX study was a phase II study investigating avelumab and cetuximab combined with FOLFOX as first-line therapy for patients with RAS/BRAF wt mCRC37. The results showed that the AVETUX regimen was feasible, with a high response rate in patients with MSS, which mainly occurred within the first 8 weeks. In the field of later line settings, tislelizumab in combination with cetuximab and irinotecan showed encouraging clinical benefits (ORR, 36.4%; DCR, 78.8%) and a tolerable safety profile in patients with refractory RAS wt mCRC patients³⁸. The AVETUXIRI study evaluated the efficacy and safety of avelumab combined with cetuximab and irinotecan in patients with refractory mCRC. The ORR was 30% and the DCR was 60% in patients with MSS and RAS/BRAF wt mCRC39. The CAVE study demonstrated that the combination of cetuximab with avelumab was a promising, well-tolerated rechallenge option for patients with RAS wt mCRC, with a median OS of 11.6 months, a median PFS of 3.6 months, and a DCR of 65%³². Panitumumab plus dual immunotherapy (ipilimumab and nivolumab) has also shown promising antitumor activity against RAS/BRAF wt, MSS, and refractory mCRC (median PFS, 5.7 months)³³. Together with the results of our study, combining anti-EGFR targeted therapy with immunotherapy is a feasible and promising strategy for treating mCRC in a third-line setting.

Anti-angiogenesis-targeted drugs plus immunotherapy is another combination treatment for refractory mCRC. The REGONIVO trial demonstrated that regorafenib plus nivolumab has encouraging clinical benefits (ORR, 36%; median PFS, 7.9 months), with manageable safety in patients with mCRC receiving more than two lines of chemotherapy⁴⁰. However, in a further phase II study, the ORR was only 27.1% in patients with MSS mCRC, which was far from satisfactory⁴¹. Another clinical study evaluating regorafenib plus nivolumab demonstrated similar results, with limited antitumor activity (ORR, 10.8%)⁴². The combination of regorafenib and dual immunotherapy (ipilimumab and nivolumab) achieved an ORR of 27.6%, a median OS of 20 months, and a median PFS of 4 months in patients with heavily pretreated MSS mCRC⁴³. Currently, the efficacy of anti-angiogenic therapy combined with immunotherapy varies greatly in patients with mCRC.

Efficacy and cytotoxicity are major concerns when evaluating combined treatment regimens. A combined regimen that achieves an effect of one plus one or more with an acceptable safety profile determines the merit of clinical transformation. Because SCT200 monotherapy has produced a good antitumor response with favorable safety for patients with KRAS/NRAS/ BRAF wt mCRC in a previous phase I trial, we also showed the survival and safety data of the dose-expansion cohort. It is worth noting that the efficacy of SCT200 plus SCT-I10A as third-line therapy for patients with RAS/BRAF wt mCRC was no better than SCT200 monotherapy. Differences in population characteristics between the two studies, as well as a relatively small sample size, may have contributed to this result. First, patients who had failed previous cetuximab treatment were included in this study, whereas in the previous SCT200 monotherapy study no patients had received front-line anti-EGFR therapy. Recent studies have demonstrated that prior use of anti-EGFR drugs significantly affect the efficacy of subsequent anti-EGFR mAb treatment. For instance, the ORR was approximately 7% in patients treated with cetuximab rechallenge treatment plus avelumab³². However, for patients who have not been treated with anti-EGFR mAbs, the response rate of combined anti-EGFR therapy with dual immunotherapy can reach 35%³³, indicating that previous anti-EGFR treatment may have influenced the efficacy of anti-EGFR mAbs as a later-line therapy. Severe TRAEs were observed more frequently in the SCT200 plus SCT-I10A cohort than the SCT200 monotherapy cohort. Combined drug cytotoxicity may hinder the expected synergistic benefits of combination therapy, particularly in patients who have undergone excessive line therapy. Advantageous population selection and optimization of drug combinations may be the future focus for clinical transformation. Finally, the combination arm only involved 21 patients and the dose-expansion cohort of the phase I trial involved 25 patients in the SCT200 monotherapy group. We did not perform a statistical analysis due to the differences in the enrolling population. Therefore, further head-to-head studies with larger sample sizes are needed to validate the efficacy of anti-EGFR mAbs combined with PD-1 inhibitors versus anti-EGFR monotherapy as a third-line treatment for mCRC.

Our study had some limitations. Based on the efficacy and safety of SCT200 monotherapy for mCRC confirmed in the phase Ib trial, we determined if SCT200 combined with SCT-I10A could achieve better efficacy. However, we found that the efficacy and safety of combined therapy were not improved significantly during the experiment, so we did not continue enrolling patients. Therefore, considering the single-arm study design and small sample size, further large-scale cohorts are warranted for clinical transformation. The SCT200 plus SCT-I10A cohort and SCT200 monotherapy cohort are not from the same study. The survival data are only presented here and statistical comparison cannot be made considering the differences in the design and enrollment criteria. Therefore, we cannot make a conclusion about better treatment regimens. Relevant randomized controlled trials should be conducted to determine whether combined SCT200 with SCT-I10A can bring more survival benefits than SCT200 monotherapy. However, based on the data from this phase Ib clinical trial, SCT200 in combination with SCT-I10A as a third-line or subsequent treatment is a promising treatment for patients with mCRC. In the future, we will also conduct a phase III clinical trial to evaluate safety and efficacy of SCT200 plus SCT-I10A and chemotherapy in patients with mCRC.

Conclusions

Anti-EGFR antibody (SCT200) in combination with anti-PD-1 antibody (SCT-I10A) showed favorable clinical efficacy and an acceptable safety profile in patients with RAS and BRAF wt metastatic colorectal cancer in third- or subsequent line settings. Therefore, this combination may be a promising, active, and safe therapeutic option. Further head-to-head studies in a large population are needed to validate whether the efficacy and safety of combined anti-EGFR therapy with anti-PD-1 therapy are superior to those of anti-EGFR monotherapy in the third-line setting.

Acknowledgements

We thank the patients and their families for participation in the study and Sinocelltech Ltd., China, for data analyses. The study was sponsored by Sinocelltech Ltd.

Grant support

This work was funded by Tianjin Key Medical Discipline (Specialty) Construction Project (Grant No. TJYXZDXK-009A), National Natural Science Foundation of China (Grant No. 82103677), and National Science and Technology Major Projects of China (Grant No. 2019ZX09732-001).

Conflict of interest statement

Liangzhi Xie has potential stock option interests in the company. The other authors have no conflict of interest to declare.

Author contributions

Conceived and designed the analysis: Yi Ba. Collected the data: Ming Bai, Chunmei Shi, Jianwei Yang, Wei Li, Xianli Yin, Chenghui Huang, Lin Shen. Contributed data or analysis tools: Yi Ba, Ming Bai, Yao Lu, Liangzhi Xie. Performed the analysis: Yi Ba, Ming Bai, Yao Lu. Wrote the paper: Yi Ba, Ming Bai, Yao Lu.

Data availability statement

The data generated in this study are available upon request from the corresponding author.

References

- Bray F, Ferlay J, Soerjomataram I, Siegel RL, Torre LA, Jemal A. Global cancer statistics 2018: GLOBOCAN estimates of incidence and mortality worldwide for 36 cancers in 185 countries. CA Cancer J Clin. 2018; 68: 394-424.
- Goldberg RM, Sargent DJ, Morton RF, Fuchs CS, Ramanathan RK, Williamson SK, et al. A randomized controlled trial of fluorouracil plus leucovorin, irinotecan, and oxaliplatin combinations in patients with previously untreated metastatic colorectal cancer. J Clin Oncol. 2004; 22: 23-30.
- Douillard JY, Cunningham D, Roth AD, Navarro M, James RD, Karasek P, et al. Irinotecan combined with fluorouracil compared with fluorouracil alone as first-line treatment for metastatic colorectal cancer: a multicentre randomised trial. Lancet. 2000; 355: 1041-7.
- Jiang Y, Yuan H, Li Z, Ji X, Shen Q, Tuo J, et al. Global pattern and trends of colorectal cancer survival: a systematic review of populationbased registration data. Cancer Biol Med. 2021; 19: 175-86.
- Yamazaki K, Nagase M, Tamagawa H, Ueda S, Tamura T, Murata K, et al. Randomized phase III study of bevacizumab plus FOLFIRI and bevacizumab plus mFOLFOX6 as first-line treatment for patients with metastatic colorectal cancer (WJOG4407G). Ann Oncol. 2016; 27: 1539-46.
- Li J, Qin S, Xu RH, Shen L, Xu J, Bai Y, et al. Effect of fruquintinib vs placebo on overall survival in patients with previously treated metastatic colorectal cancer: the FRESCO randomized clinical trial. JAMA. 2018; 319: 2486-96.
- 7. Grothey A, Van Cutsem E, Sobrero A, Siena S, Falcone A, Ychou M, et al. Regorafenib monotherapy for previously treated metastatic

Bai et al. Third-line SCT-I10A Plus SCT200 for mCRC

colorectal cancer (CORRECT): an international, multicentre, randomised, placebo-controlled, phase 3 trial. Lancet. 2013; 381: 303-12.

- Xu J, Kim TW, Shen L, Sriuranpong V, Pan H, Xu R, et al. Results of a randomized, double-blind, placebo-controlled, phase III trial of Trifluridine/Tipiracil (TAS-102) monotherapy in Asian patients with previously treated metastatic colorectal cancer: the TERRA study. J Clin Oncol. 2018; 36: 350-8.
- Mayer RJ, Van Cutsem E, Falcone A, Yoshino T, Garcia-Carbonero R, Mizunuma N, et al. Randomized trial of TAS-102 for refractory metastatic colorectal cancer. N Engl J Med. 2015; 372: 1909-19.
- Le DT, Kim TW, Van Cutsem E, Geva R, Jager D, Hara H, et al. Phase II open-label study of pembrolizumab in treatment-refractory, microsatellite instability-high/mismatch repair-deficient metastatic colorectal cancer: KEYNOTE-164. J Clin Oncol. 2020; 38: 11-9.
- Overman MJ, McDermott R, Leach JL, Lonardi S, Lenz HJ, Morse MA, et al. Nivolumab in patients with metastatic DNA mismatch repair-deficient or microsatellite instability-high colorectal cancer (CheckMate 142): an open-label, multicentre, phase 2 study. Lancet Oncol. 2017; 18: 1182-91.
- Overman MJ, Lonardi S, Wong KYM, Lenz HJ, Gelsomino F, Aglietta M, et al. Durable clinical benefit with nivolumab plus ipilimumab in DNA mismatch repair-deficient/microsatellite instability-high metastatic colorectal cancer. J Clin Oncol. 2018; 36: 773-9.
- Le DT, Uram JN, Wang H, Bartlett BR, Kemberling H, Eyring AD, et al. PD-1 blockade in tumors with mismatch-repair deficiency. N Engl J Med. 2015; 372: 2509-20.
- Bao X, Zhang H, Wu W, Cheng S, Dai X, Zhu X, et al. Analysis of the molecular nature associated with microsatellite status in colon cancer identifies clinical implications for immunotherapy. J Immunother Cancer. 2020; 8: e001437.
- 15. Limagne E, Euvrard R, Thibaudin M, Rebe C, Derangere V, Chevriaux A, et al. Accumulation of MDSC and Th17 cells in patients with metastatic colorectal cancer predicts the efficacy of a FOLFOX-bevacizumab drug treatment regimen. Cancer Res. 2016; 76: 5241-52.
- Van Cutsem E, Kohne CH, Hitre E, Zaluski J, Chang Chien CR, Makhson A, et al. Cetuximab and chemotherapy as initial treatment for metastatic colorectal cancer. N Engl J Med. 2009; 360: 1408-17.
- 17. Qin S, Li J, Wang L, Xu J, Cheng Y, Bai Y, et al. Efficacy and tolerability of First-Line Cetuximab Plus Leucovorin, Fluorouracil, and Oxaliplatin (FOLFOX-4) versus FOLFOX-4 in patients with RAS wild-type metastatic colorectal cancer: the open-label, randomized, phase III TAILOR trial. J Clin Oncol. 2018; 36: 3031-9.
- Douillard JY, Siena S, Cassidy J, Tabernero J, Burkes R, Barugel M, et al. Final results from PRIME: randomized phase III study of panitumumab with FOLFOX4 for first-line treatment of metastatic colorectal cancer. Ann Oncol. 2014; 25: 1346-55.
- Peeters M, Price TJ, Cervantes A, Sobrero AF, Ducreux M, Hotko Y, et al. Randomized phase III study of panitumumab with

fluorouracil, leucovorin, and irinotecan (FOLFIRI) compared with FOLFIRI alone as second-line treatment in patients with metastatic colorectal cancer. J Clin Oncol. 2010; 28: 4706-13.

- Amado RG, Wolf M, Peeters M, Van Cutsem E, Siena S, Freeman DJ, et al. Wild-type KRAS is required for panitumumab efficacy in patients with metastatic colorectal cancer. J Clin Oncol. 2008; 26: 1626-34.
- Price TJ, Peeters M, Kim TW, Li J, Cascinu S, Ruff P, et al. Panitumumab versus cetuximab in patients with chemotherapyrefractory wild-type KRAS exon 2 metastatic colorectal cancer (ASPECCT): a randomised, multicentre, open-label, noninferiority phase 3 study. Lancet Oncol. 2014; 15: 569-79.
- 22. Parseghian CM, Napolitano S, Loree JM, Kopetz S. Mechanisms of innate and acquired resistance to anti-EGFR therapy: a review of current knowledge with a focus on rechallenge therapies. Clin Cancer Res. 2019; 25: 6899-908.
- Sforza V, Martinelli E, Ciardiello F, Gambardella V, Napolitano S, Martini G, et al. Mechanisms of resistance to anti-epidermal growth factor receptor inhibitors in metastatic colorectal cancer. World J Gastroenterol. 2016; 22: 6345-61.
- 24. Siravegna G, Mussolin B, Buscarino M, Corti G, Cassingena A, Crisafulli G, et al. Clonal evolution and resistance to EGFR blockade in the blood of colorectal cancer patients. Nat Med. 2015; 21: 827.
- 25. Cremolini C, Rossini D, Dell'Aquila E, Lonardi S, Conca E, Del Re M, et al. Rechallenge for patients with RAS and BRAF wild-type metastatic colorectal cancer with acquired resistance to first-line cetuximab and irinotecan: a phase 2 single-arm clinical trial. JAMA Oncol. 2019; 5: 343-50.
- Inoue Y, Hazama S, Suzuki N, Tokumitsu Y, Kanekiyo S, Tomochika S, et al. Cetuximab strongly enhances immune cell infiltration into liver metastatic sites in colorectal cancer. Cancer Sci. 2017; 108: 455-60.
- Lian G, Chen S, Ouyang M, Li F, Chen L, Yang J. Colon cancer cell secretes EGF to promote M2 polarization of TAM through EGFR/ PI3K/AKT/mTOR pathway. Technol Cancer Res Treat. 2019; 18: 1533033819849068.
- Bakema JE, van Egmond M. Fc receptor-dependent mechanisms of monoclonal antibody therapy of cancer. Curr Top Microbiol Immunol. 2014; 382: 373-92.
- 29. Srivastava RM, Trivedi S, Concha-Benavente F, Hyun-Bae J, Wang L, Seethala RR, et al. STAT1-induced HLA class I upregulation enhances immunogenicity and clinical response to Anti-EGFR mAb cetuximab therapy in HNC patients. Cancer Immunol Res. 2015; 3: 936-45.
- 30. Jie HB, Schuler PJ, Lee SC, Srivastava RM, Argiris A, Ferrone S, et al. CTLA-4(+) regulatory T cells increased in cetuximab-treated head and neck cancer patients suppress NK cell cytotoxicity and correlate with poor prognosis. Cancer Res. 2015; 75: 2200-10.
- 31. Ferris RL, Lenz HJ, Trotta AM, Garcia-Foncillas J, Schulten J, Audhuy F, et al. Rationale for combination of therapeutic antibodies targeting tumor cells and immune checkpoint receptors: harnessing innate and adaptive immunity through IgG1 isotype immune effector stimulation. Cancer Treat Rev. 2018; 63: 48-60.

Cancer Biol Med Vol xx, No x Month 2023

- 32. Martinelli E, Martini G, Famiglietti V, Troiani T, Napolitano S, Pietrantonio F, et al. Cetuximab rechallenge plus avelumab in pretreated patients with RAS wild-type metastatic colorectal cancer: the phase 2 single-arm clinical CAVE trial. JAMA Oncol. 2021; 7: 1529-35.
- 33. Lee MS, Loehrer PJ, Imanirad I, Cohen S, Ciombor KK, Moore DT, et al. Phase II study of ipilimumab, nivolumab, and panitumumab in patients with KRAS/NRAS/BRAF wild-type (WT) microsatellite stable (MSS) metastatic colorectal cancer (mCRC). J Clin Oncol. 2021; 39: 7.
- 34. Zhang W, Han X, Yang L, Song Y, Xie L, Gai W, et al. Safety, pharmacokinetics and efficacy of SCT200, an anti-EGFR monoclonal antibody in patients with wild-type KRAS/NRAS/ BRAF metastatic colorectal cancer: a phase I dose-escalation and dose-expansion study. BMC Cancer. 2022; 22: 1104.
- Zhou X, Xiao Q, Fu D, Zhang H, Tang Y, He J, et al. Efficacy of rigosertib, a small molecular RAS signaling disrupter for the treatment of KRAS-mutant colorectal cancer. Cancer Biol Med. 2021; 19: 213-28.
- Yi C, Chen L, Lin Z, Liu L, Shao W, Zhang R, et al. Lenvatinib targets FGF receptor 4 to enhance antitumor immune response of anti-programmed cell death-1 in HCC. Hepatology. 2021; 74: 2544-60.
- Tintelnot J, Ristow I, Sauer M, Simnica D, Schultheiss C, Scholz R, et al. Translational analysis and final efficacy of the AVETUX trial -Avelumab, cetuximab and FOLFOX in metastatic colorectal cancer. Front Oncol. 2022; 12: 993611.
- 38. Xu X, Yu Y, Wang Y, Cui Y, Li W, Liang L, et al. Efficacy and safety of tislelizumab plus cetuximab and irinotecan in patients with previously treated RAS wild-type advanced colorectal cancer:

preliminary findings of a phase II, single-arm study. J Clin Oncol. 2022; 40: 3566.

- 39. Van Den Eynde M, Huyghe N, De Cuyper A, Sinapi I, Ferrier M, Gilet M, et al. Interim analysis of the AVETUXIRI trial: avelumab combined with cetuximab and irinotecan for treatment of refractory microsatellite stable (MSS) metastatic colorectal cancer (mCRC)—a proof of concept, open-label, nonrandomized phase IIa study. J Clin Oncol. 2021; 39: 80.
- 40. Fukuoka S, Hara H, Takahashi N, Kojima T, Kawazoe A, Asayama M, et al. Regorafenib plus nivolumab in patients with advanced gastric or colorectal cancer: an open-label, dose-escalation, and dose-expansion phase Ib Trial (REGONIVO, EPOC1603). J Clin Oncol. 2020; 38: 2053-61.
- 41. Fakih M, Raghav KPS, Chang DZ, Bendell JC, Larson T, Cohn AL, et al. Single-arm, phase 2 study of regorafenib plus nivolumab in patients with mismatch repair-proficient (pMMR)/microsatellite stable (MSS) colorectal cancer (CRC). J Clin Oncol. 2021; 39: 3560.
- Kim RD, Kovari BP, Martinez M, Xie H, Sahin IH, Mehta R, et al. A phase I/Ib study of regorafenib and nivolumab in mismatch repair proficient advanced refractory colorectal cancer. Eur J Cancer. 2022; 169: 93-102.
- 43. Guo Y, Zhang W, Ying J, Zhang Y, Pan Y, Qiu W, et al. Preliminary results of a phase 1b study of fruquintinib plus sintilimab in advanced colorectal cancer. J Clin Oncol. 2021; 39: 2514.

Cite this article as: Bai M, Lu Y, Shi C, Yang J, Li W, Yin X, et al. Phase Ib study of anti-EGFR antibody (SCT200) in combination with anti-PD-1 antibody (SCT100A) for patients with RAS/BRAF wild-type metastatic colorectal cancer. Cancer Biol Med. 2023; x: xx-xx. doi: 10.20892/j.issn.2095-3941.2023.0301