ORIGINAL ARTICLE



Calcium channel $\alpha 2\delta 1$ subunit as a novel biomarker for diagnosis of hepatocellular carcinoma

Sana Amhimmid Badr¹, Maryan Waheeb Fahmi², Manal Mahmoud Nomir³, Mamdouh Mohammad El-Shishtawy¹

¹Biochemistry Department, Faculty of Pharmacy; ²Medical Oncology Unit, Internal Medicine Department, Faculty of Medicine; ³Clinical Pathology Department, Students Hospital, Mansoura University, Mansoura 35516, Egypt

ABSTRACT	Objective: Hepatocellular carcinoma (HCC) is the fifth most common malignancy worldwide. The identification of new simple, inexpensive and highly accurate markers for HCC diagnosis and screening is needed. This case-control study evaluates the role of annexin A2 and voltage-gated calcium channels α2δ1 subunit as serum biomarkers for HCC diagnosis. Methods: The study comprised three groups: group 1, 50 patients with an initial diagnosis of HCC associated with chronic hepatitis C virus infection; group 2, 25 patients diagnosed with chronic hepatitis C virus infection and cirrhosis without any evidence of HCC; and group 3, 15 healthy controls. All participants were subjected to clinical and laboratory investigations, and radiological scanning. The serum levels of alpha-fetoprotein (AFP), annexin A2, and the α2δ1 subunit were evaluated by using
	ELISA technique. Results: The serum levels of annexin A2 significantly increased in patients with HCC (10.4 ± 2.5 ng/mL; $P<0.001$) or with cirrhosis (9.31 ± 1.8 ng/mL; $P<0.001$) comparing to that of healthy controls (0.296 ± 0.09 ng/mL). However, there was no significant difference in serum annexin A2 levels in patients with HCC comparing to those with cirrhosis. Serum $\alpha 2\delta 1$ subunit significantly increased in patients with HCC (20.12 ± 3.7 ng/mL) comparing to that in patients with cirrhosis (10.41 ± 3.4 ng/mL, $P<0.001$) and healthy controls (10.2 ± 2.9 ng/mL, $P<0.001$). Conclusions: The serum $\alpha 2\delta 1$ subunit may function as a new biomarker for HCC diagnosis. Conversely, serum annexin A2 has low diagnostic value as an HCC marker, especially in patients with underlying cirrhosis.
KEYWORDS	Hepatocellular carcinoma; tumor initiation cell marker; $\alpha 2\delta 1$ subunit; annexin A2; alpha-fetoprotein

Introduction

Liver cancer is considered to be a global health dilemma. Globally, it is the fifth most prevalent malignancy and the second leading cause of cancer related mortality¹. In Egypt, liver cancer is the most common malignancy in men and the second most common cancer in women, as declared by the National Population-Based Registry Program of Egypt 2008–2011². Hepatocarcinogenesis is considered a complex, slow, and progressive multistep process³.

Huge efforts have been undertaken to achieve the early detection or prevention of this fatal cancer in an attempt to improve patient survival and quality of life. The identification of new accurate, valid and non-invasive serum

Correspondence to: Mamdouh Mohammad El-Shishtawy E-mail: mshisht@mans.edu.eg Received November 18, 2017; accepted December 20, 2017. Available at www.cancerbiomed.org Copyright © 2018 by Cancer Biology & Medicine proteins as diagnostic biomarkers for hepatocellular carcinoma (HCC) forms part of HCC research⁴.

Annexin A2 (ANXA2, annexin II), also known as placental anticoagulant protein IV and p36, is a member of the calcium and phospholipid-binding protein families. The protein, which is expressed in endothelial cells, macrophages, mononuclear cells, and several cancers exists as a monomer or heterotetramer⁵. The main biochemical characteristics of annexin A2 are the calcium-dependent association with phospholipids and an actin cytoskeleton. It is involved in endocytosis, exocytosis and cell polarization⁶, and is considered a cellular redox regulatory protein⁷, and interacts with tissue plasminogen activator and its substrate, plasminogen⁸. The aberrant expression of annexin A2 was found in several solid cancers, such as HCC9, lung¹⁰, breast¹¹, gastric¹², and colorectal cancer¹³. The overexpression of annexin A2 was also detected in hematological malignancies such as acute lymphoblastic leukemia¹⁴ and acute promyelocytic leukemia¹⁵. It regulates several steps in the carcinogenesis process, such as tumor cell to cell adhesion,

growth, invasion, metastasis, and angiogenesis¹⁶. Annexin A2 prevents radiation-induced apoptosis¹⁷, and regulates immune responses¹⁸.

Voltage-gated calcium channels (VGCC) exist throughout the body and perform several key physiological functions. VGCC activation is mandatory for the release of neurotransmitters at synapses in the brain in addition to spinal and hormone secretion¹⁹. The $\alpha 2/\delta$ subunit is a transmembrane protein that forms glycosyl-phosphatidylinositol (GPI) anchored protein²⁰, which can change the calcium channel function by increasing the rate and voltage dependent calcium channel gating²¹. The VGCC α2/δ subunit is a member of the $\alpha 2/\delta$ subunit family, which is encoded by CACNA2D1 and has five isoforms. The $\alpha 2/\delta$ subunit is as a functional hepatic cancer stem cell, a marker of tumor-initiating cells and controls calcium influx into liver tumor-initiating cells through L and N-type voltage-gated calcium channels. The overexpression of $\alpha 2/\delta$ was attributed to the increase of Ca²⁺ in Hep-11 cells, whereas the knockdown of $\alpha 2/\delta$ in Hep-12 cells contributed to a decrease of Ca²⁺. The $\alpha 2/\delta$ subunit upregulated the expression of the a1B, a1C, and a1F subunits. Moreover, α2/δ knockdown inhibited ERK1/2 phosphorylation and enhanced apoptosis²², furthermore, is implicated in extracellular signaling²³.

This work aimed to evaluate serum annexin A2 and voltage-gated calcium channel subunit $\alpha 2/\delta 1$ as potential new diagnostic biomarkers for HCC.

Patients and methods

Patients

This study is considered to represent a case-control study, which was conducted between February and October in 2016. Serum blood samples were collected and analyzed from 75 patients and from 15 apparently healthy volunteers who were classified into three groups.

Group I: 50 patients with HCC, who presented and were treated at the Oncology Center of Mansoura University, Mansoura, Egypt.

Group II: 25 patients with chronic hepatitis C infection and cirrhosis without any evidence of HCC, who were treated at the Outpatient Clinics of Specialized Medical Hospital, Mansoura University, Mansoura, Egypt.

Group III: 15 apparently healthy volunteers comprise the normal control group; all were without histories of any medical disorder, acute or chronic liver diseases, and were sero-negative for hepatitis B surface antigen (HBsAg), hepatitis C virus antibodies (anti-HCV), and human immunodeficiency virus (HIV) antibodies.

The protocol of the study was reviewed and approved by the Research Ethics Committee of the Faculty of Pharmacy, Mansoura University, Mansoura, Egypt. The study complied with the ethics principles of the 1964 declaration of Helsinki and all subsequent revisions in addition to the guidelines of Good Clinical Practice (GCP).

All participants in the study have signed informed consent.

Methods

All patients and the volunteers in the control group were subjected to full a clinical evaluation (clinical examination history collection). The laboratory investigations included complete blood count (CBC), liver function tests, including alanine aminotransferase (ALT), aspartate aminotransferase (AST), gamma glutamyl transferase (GGT), prothrombin time (PT), international normalized ratio (INR), serum albumin, serum total bilirubin (T. Bil), viral markers (HCVantibodies, HBs-antigen, and HIV-antibodies), serum creatinine, random blood sugar, and serum levels of alphafetoprotein (AFP), annexin A2, and the $\alpha 2\delta 1$ subunit. The radiological investigations included ultrasonography for all patients (group I, II) and the control group. Ultrasound studies were conducted to evaluate the liver portal vein and spleen. Ultrasonography was used for the initial detection of hepatic focal lesions, and triphasic computed tomography (CT) scans or dynamic contrast-enhanced magnetic resonance imaging (MRI) was used to confirm the diagnosis of HCC in the presence of underlying cirrhosis. The diagnosis of HCC was in accordance with the National Comprehensive Cancer Network guidelines version 1.2016²⁴.

All patients in the enrolled groups were > 18 years old, performance status (PS) \leq 2 according to Eastern Cooperative Oncology Group, performance status in addition to Child–Pugh classification A. Patients with other types of malignancy, pregnancy, advanced organ failure, active infection in addition to advanced medical comorbidity were excluded from the study.

Blood sample collection and storage

All blood samples were collected at time of diagnosis. Fasting blood samples (5 mL) were collected from all patients and control groups and divided into two portions. The first portion was collected within tubes containing ethylenediaminetetra-acetic acid (EDTA) and analyzed within 5 h. The second portion was collected in a Monovette without additives. This blood was left to clot for 20–30 min at

37°C, followed by centrifugation at 1700 rpm for 15 min to obtain the clear non-hemolyzed serum. When the analysis was not performed immediately, the samples were frozen and stored at 80°C until use.

Biochemical analysis parameters

Complete blood counts, liver function tests in the form of serum ALT, AST, GGT activities, and total bilirubin and albumin levels, prothrombin time and INR, serum creatinine, and random blood sugar levels were measured by using commercially available kits.

Viral markers (HBsAg, anti-HCV antibodies, and HIV antibodies) and serum AFP level was measured by using ELISA kits (Diametra, Italy).

The serum concentration for annexin A2 was determined by a commercially available ELISA kit (Mybiosource, catalog no: MBS 760680, USA).

The serum concentration of the $\alpha 2\delta 1$ subunit was measured by using an ELISA kits (Mybiosource, catalog No. MBS 9330037, USA).

Statistical analysis

IBM SPSS Advanced Statistics version 20 (SPSS Inc., Chicago, IL, USA) was used to compute the statistical analysis. A Chi-square test was used to estimate the relationship between the qualitative variables, which were presented as frequencies and percentages. The quantitative variables were presented as the mean ± standard deviation or median percentile of the inter-quartile range (25th to 75th) for data that were not normally distributed (SD > 25% of mean) and were analyzed by using the Mann-Whitney test; comparison between two / all study groups was conducted by using the Kruskal-Wallis test (non-parametric ANOVA). The receiver operating characteristic (ROC) curve was applied to identify the best cut-off values for annexin A2, the α2δ1 subunit, and AFP. P values of < 0.05 and < 0.01 were considered to represent significant and highly significant changes respectively.

Results

Group I comprised 50 patients with HCC (11 women and 39 men; 50–73 years old; mean age, 60.34 ± 6.19 years old), who had performance status ≤ 2 , and Child- Pugh score A at the time of diagnosis. All patients developed HCC in addition to cirrhosis, which was related to chronic HCV infection and all

patients were sero-negative for HBV and HIV antibodies. Fifteen patients (30%) had single hepatic focal lesions, 35 patients (70%) had multiple hepatic focal lesions. Sixteen patients (32%) had unilobar tumors, 34 patients (68%) had bilobar tumors, and portal vein thrombi were detected in 22 patients (44%). Twenty-nine patients (58%) had tumors \leq 5 cm and 21 patients (42%) had tumors \geq 5 cm. Metastasis was detected in 7 patients (14%).

Group II comprised 25 patients with cirrhosis (13 women and 12 men; 20–78 years old, mean age, 50 ± 13.23 years old). All patients were sero-positive for HCV antibodies and sero-negative for HBV and HIV infections.

Group III comprised 15 apparently healthy volunteers (4 women and 11 men, 20–36 years old, mean age, 26 ± 3.6 years old). All patients were sero-negative for HCV, HBV, and HIV antibodies, with normal clinical; laboratory, and radiological findings.

The patients in group I and group II experienced a significant decrease in the concentration of serum albumin and in platelet count compared with the group III, with a non-significant increase in serum albumin concentration and platelet count in group I compared with group III and a highly significant increase in serum was detected in group I and II in comparison with group III (**Table 1**).

Patients in group I and group II displayed a significant increase in serum AST, ALT, and GGT activities and total bilirubin concentration compared with group III, whereas no significant difference in serum GGT activity was observed in patients in group I compared with patients in group II (**Table 1**).

No significant difference was found in the serum levels of annexin A2 or the $\alpha 2\delta 1$ subunit and the clinicopathological features of patients with HCC with age, sex, tumor size, portal vein invasion, metastasis, Child Pugh score of 5 and 6, and performance status (1 and 2). For AFP, no statistical significance was found, except for tumor size (P = 0.02). The serum level of AFP was higher in larger tumors (**Table 2**).

Measurement of serum annexin A2 for HCC diagnosis

The serum levels of annexin A2 were significantly higher in group I (mean = 10.04 ng/mL) and group II (mean = 9.31 ng/mL) compared with group III (mean = 0.296 ng/mL) at P < 0.001. However, no significant difference was observed in the annexin A2 serum level between patients in group I and group II (**Table 3, Figure 1**).

When ROC calculation and analysis was used to study the

 Table 1
 Laboratory parameters among groups

	Control (n=15)	Cirrhosis (n=25)	HCC (<i>n</i> =50)	Test of significance	
WBCs (count × 10 ³ /µL)					
Mean ± SD	6.68±1.95	6.53±1.7	7.17±2.9	<i>F</i> =0.65	
Range	4–10.3	3.64–9.1	2.54–17.03		
Hb (g/dL)					
Mean ± SD	13.67±1.51	13.11±2.7	12.9±1.9	F=0.76	
Range	10.4–15.9	6.69–15.7	8.23–15.8		
PLT (count × 10³/µL)					
Median (IQR)	196 (170–229)	142\$ (113–204)	142.5\$ (100.89–202.25)	<i>KW</i> χ ² =7.21	
Range	152–239	14–335	32.86–455		
PT (seconds)					
Mean ± SD	13.05±0.79	13.46±1.65	14.62 ^{\$*} ±1.97	F=6.6	
Range	12–13.6	11.2–18.5	12–24.7		
NR (seconds)					
Mean ± SD	1.14 ± 0.11	1.11 ± 14	1.24 ^{\$*} ±0.16	F=8.4	
Range	1–1.38	0.93–1.48	1–2		
ALT (U/L)					
Median (IQR)	37.0 (20–55)	40.22\$ (28.44-78.5)	50.25 ^{\$*} (36.85–75.66)	<i>KW</i> χ ² =29.8	
Range	10-80	13–155	15.12–178.61		
AST (U/L)					
Median (IQR)	28.0 (21.0 -38.0)	48.0\$ (28.15–69.5)	70.5 ^{\$*} (54.7–92.5)	$KW\chi^2 = 7.2$	
Range	17–48	21–138	22.6–222.3		
Albumin (g/dL)					
Mean ± SD	4.48±0.28	4.04 ^{\$} ±0.52	3.80 ^{\$} ±0.64	F=8.49	
Range	3.90-4.80	3.10-5.00	2.80-5.04		
T.Bil (mg/dL)					
Mean ± SD	0.61±0.15	0.94 ^{\$} ±0.33	1.28 ^{\$} ±0.5	F=16.06	
Range	0.40-0.90	0.60-1.70	0.45–2.68		
GGT (U/L)					
Median (IQR)	14.0 (11.0–19.7)	33.6 ^{\$} (17.2–62.5)	33.15 ^{\$} (18.6–53.85)	<i>KW</i> χ ² =14.6	
Range	7–27	5.50-110.8	6.30–121		

n: number of subjects in each group, IQR: interquartile range, SD: standard deviation, HCC: hepatocellular carcinoma, WBCs: white blood cells, Hb: hemoglobin, PLT: platelets, INR: international normalized ratio, ALT: alanine aminotransferase, AST: aspartate aminotransferase, T.Bil: total bilirubin, GGT: gama glutamyl transferase, KW χ^2 : Kruskal -Wallis test, F: One Way ANOVA test, \$: significance against control group (*P*<0.05), *: significance against cirrhotic group (*P*<0.05)

potential of annexin A2 as a biomarker for the diagnosis of HCC at a cut-off \geq 9.82 ng/mL, the area under the curve (AUC) was 0.606 and the *P*-value was 0.135. These values were not statistically significant for diagnosis and the diagnostic accuracy was 49% (**Table 4**, **Figure 2**).

Detection of serum α2δ1 subunit for HCC diagnosis

The serum level of the $\alpha 2\delta 1$ subunit was significantly higher with patients in group I (mean = 20.12 ng/mL) compared

	Annexin A2	Р	α2δ1 subunit	Р	AFP	Р
Age, years		0.92		0.71		0.24
Up to 60	10.06±2.5		19.9±3.7		560 (29–1000)	
> 60	10±2.5		20.3±3.8		1000 (71–1000)	
Sex		0.87		0.37		0.43
Male	10.07±2.5		20.37±3.5		1000 (128–1000)	
Female	9.93±2.6		19.22±4.3		51 (14–1000)	
Hepatic lesions		0.46		0.66		0.92
Single	9.6±2.1		20.4±3.4		627.5 (33–1000)	
Multiple	10.2±2.6		19.9±3.8		960 (41–1000)	
Vascular invasion		0.59		0.23		0.73
Present	10.3±2.7		20.8±4.01		980 (24–1000)	
Absent	9.87±2.42		19.56±3.4		418 (48.5–1000)	
Tumor size, cm		0.82		0.62		0.02
≤ 5	10.26±2.7		20.2± 3.7		53 (32–1000)	
> 5	9.9± 2.4		20± 3.74		1000 (258–1000)	
Metastasis		0.43		0.23		0.30
Yes	11.3±1.4		18.6±1.3		1000 (937.7–1000)	
No	9.83±2.6		20±3.6		493 (33–1000)	
Child score		0.66		0.26		0.99
5	10.19±2.2		19.5±3.5		787.8 (39–1000)	
6	9.8±2.8		20.7±3.8		743 (37.7–1000)	
ECOG PS score		0.23		0.23		0.7
1	10.5±2		19.3±3.3		560.2 (43.5–1000)	
2	9.6±2.7		20.6±3.9		1000 (30.5–1000)	

Table 2 Comparison among the annexin A2 (ng/mL), α2δ1 subunit (ng/mL) and AFP (ng/mL), as well as clinicopathological features of HCC

Data were presented as median in addition to IQR. AFP: alpha fetoprotein, ECOG: Eastern Cooperative Oncology Group.

with the patients in group II (mean = 10.41 ng/mL, P < 0.001) or the group I (mean = 10.2 ng/mL, P < 0.001), (**Table 3, Figure 1**).

When the ROC curve was applied to select the cut-off value, the data revealed that the serum level of the $\alpha 2\delta 1$ subunit at the cut-off value ≥ 14.22 ng/mL had a sensitivity of 100%, a specificity of 96%, a positive predictive value (PPV) of 98%, and a negative predictive value (NPV) of 100%. The AUC showed a high accuracy for the $\alpha 2\delta 1$ subunit (AUC = 0.97) compared with AFP (AUC = 0.94) or annexin A2 (AUC = 0.606), as illustrated in (**Table 4**, **Figure 2**), so the serum level of $\alpha 2\delta 1$ subunit may be a novel diagnostic biomarker.

Discussion

In majority of patients, HCC has a high prevalence and

dismal prognosis. The screening of high risk groups by serum AFP level and hepatic ultrasonography every 6 months is a common practice²⁵. Despite this, AFP is usually not elevated in the early stages of HCC26. The updated American Association for Study of Liver Diseases guidelines no longer recommend the serum AFP level as part of the diagnostic procedure for HCC. AFP does not provide a sensitive or specific test for HCC and is elevated in some cases of intrahepatic cholangiocarcinoma, metastasis to liver, and other non-malignant conditions^{24,26}. This work revealed that an AFP of < 400 ng/mL in approximately 21 of 50 (42%) of the patients with HCC and cirrhosis related to chronic HCV infection. No statistically significant correlation was observed between the serum AFP level clinicopathological features (age, sex, vascular invasion, or metastasis), except for tumor size. The serum AFP at the cut-off level of 418.5 ng/mL had a

Item	Control (n=15)	Cirrhosis (n=25)	HCC (<i>n</i> =50)	Test of significance	
Annexin A (ng/mL)					
Mean ± SD	0.296 ± 0.09	$9.31^{\pm} \pm 1.8$	10.04 ^{\$} ± 2.5	F=127.23	
Range	0.143-0.54	6.59–12.99	5.1–14.54		
α2δ1 subunit (ng/mL)					
Mean ± SD	10.2 ± 2.98	10.41 ± 3.4	20.12 ^{\$*} ± 3.7	F=86.47	
Range	6.69–15.52	7.06–23.76	14.87–28.38		
AFP (ng/mL)					
Median (IQR)	0.84 (0.6–0.99)	4.49\$ (2.35–9.1)	787 ^{\$*} (39–1000)	$KW\chi^2 = 57.3$	
Range	0.5-1.78	0.69-86.2	1-1000		

Table 3	Serum levels of annexin A	$\alpha 2\delta 1$ subunit and AFP in studied	groups using ELISA tests

HCC: hepatocellular carcinoma, IQR: interquartile range, compared using Mann-Whitney test, $KW\chi 2$: Kruskal-Wallis test, F: one way ANOVA test, *n*: number of subjects in each group, \$: significance against control group (P<0.05), *: significance against cirrhotic group (P<0.05).

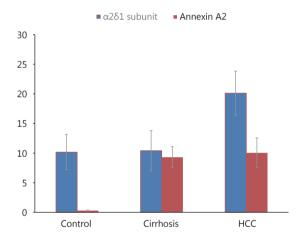

Figure 1 Serum levels of annexin A2 (ng/mL) and $\alpha 2\delta 1$ subunit (ng/mL)(mean ± SD) in studied groups.

sensitivity of 58%, a negative predictive value of 54%, and a diagnostic accuracy of 72%. These data were in agreement with the analysis performed on AFP levels in 309 pathologically confirmed patients with HCC, which showed that serum AFP was not a sensitive biomarker, especially in

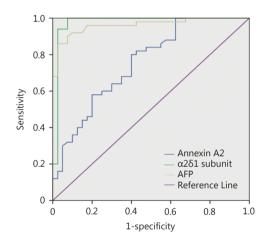

Figure 2 ROC curve comparing annexin A2, $\alpha 2\delta 1$ subunit and AFP in HCC patients.

the early stages of HCC. This analysis contributed to the inconclusive correlation between AFP and many clinical pathological features in most studies with an arbitrarily chosen AFP cut-off in different populations and in different geographic areas²⁶.

Table 4 Diagnostic accuracy of annexin A2, α2δ1 subunit and alpha fetoprotein (AFP) in HCC patients

Item	AUC	Р	Cut-off point	Sensitivity (%)	Specificity (%)	PPV (%)	NPV (%)	Accuracy (%)
Annexin A2 (ng/dL)	0.606	0.135	≥ 9.82	58%	68%	78%	44%	49%
α2δ1 subunit (ng/dL)	0.977	<0.001	≥14.22	100.0	96.0	98.0	100.0	98.7
AFP (ng/dL)	0.942	< 0.001	≥418.5	58.0	100.0	100.0	54.3	72.0

HCC: hepatocellular carcinoma, AUC: area under the curve, PPV: the value of positive predictive, NPV: the value of negative predictive.

This study found that the serum levels of annexin A2 were significantly elevated in patients with HCC and patients with cirrhosis compared with the normal control group at P <0.001; but no statistically significant difference was observed in serum annexin A2 levels between patients with HCC and patients with cirrhosis and no statistically significant correlation was found serum annexin A2 level and clinicopathological features, such as age, sex, tumor size, vascular invasion, or metastasis. These results were similar to those published by Liu et al.27 who concluded that neither serum nor tissue annexin A2 were useful biomarkers for the diagnosis of patients with HCC and cirrhosis, but may instead be a marker of liver cirrhosis. Moreover, Liu et al.27 found no significant correlation between the levels of either serum or tissue annexin A2 and the tumor characteristics. In addition, El-abd et al.²⁸ and Ibrahim et al.²⁹ found no significant correlations between the levels of serum or tissue annexin A2 and the tumor clinicopathological characteristics. However, El-abd et al.²⁸, Ibrahim et al.²⁹, and Shaker et al.³⁰ found that serum levels of annexin A2 were significantly increased in patients with HCC compared with patients with chronic liver disease and the control group. No significant difference was detected between patient with chronic liver disease and the controls. This discrepancy from our results could be explained partly by the variability in the characteristics of included populations by Mohammad et al.³¹ who found that levels of annexin A2 protein and mRNA were rarely found in both normal and chronic hepatitis liver tissues, but were overexpressed at both the transcriptional and translational levels in malignant and nonmalignant cirrhotic regions of HCC. Zhang et al.³² who dynamically studied the proteins related to hepatic fibrogenesis in various stages (S0-1, S2, and S3-4) through plasma membrane proteomic technology, found that annexin A2 was highly elevated in S4 compared to that S0-1 and concluded that annexin A2 was a valid biomarker for noninvasive diagnosis of hepatic fibrosis. Elgezawy et al.33 also found that the serum annexin A2 level was significantly elevated in liver fibrosis, liver cirrhosis, early and late HCC, but was not elevated in patients with chronic hepatitis compared with the control group (P < 0.01).

To the best of our knowledge, this study is the first to evaluate the $\alpha 2\delta 1$ subunit of VGCC as a potential biomarker for HCC diagnosis. The results revealed that the serum level of the $\alpha 2\delta 1$ subunit was highly promising as a single, non-invasive biomarker for the diagnosis and early detection of HCC, as it was significantly higher in patients with HCC compared to patients with cirrhosis and the normal control group (P < 0.001), with 100% sensitivity, 96% specificity,

98% PPV, and 100% NPV, 98.7% accuracy when the ROC curve was used to select the optimal cut-off point (14.22 ng/dL), and an AUC of 0.977.

No statistically significant correlation was found between the serum level of the $\alpha 2\delta 1$ subunit and the clinicopathological features of patients.

VGCCs are functionally activated in non-excitable cells, furthermore, they contribute to Ca²⁺ dependent signaling processes³⁴. VGCCs are expressed in several cancers at both the gene and protein levels³⁵, and are implicated in many of the hallmarks of cancer biology³⁴, proposed by Hanahan and Weinberg³⁶, which are: sustaining proliferative signaling pathways, escaping growth suppression, resistance to cell death, enabling replicative immortality, inducing angiogenesis, activating invasion and metastasis, and finally, enabling the hallmarks of reprogramming energy metabolism and evading destruction by immune response³⁶. L-type channel voltage-gated calcium channels have been found in lymphocytes, although their functional role is not determined³⁷. Buchanan & McCloskey³⁴ indicated the potential of repurposing calcium channel blockers for cancer therapy.

Zhao et al.²² identified the $\alpha 2\delta 1$ subunit as a functional liver tumor - initiating cell marker. The $\alpha 2\delta 1$ subunit plays a crucial role in cell adhesion/extracellular signaling, which is not clearly related to traditional calcium channel functions²³. The eradication of hepatic cancer stem cells is a target for the improvement of the outcome of patients with HCC³⁸. Although pregabalin and gabapentin are known to bind to both the $\alpha 2\delta 1$ and $\alpha 2\delta 2$ subunits, which are present in the central nervous system and neuronal tissues³⁹; the exact mechanism of action is not completely clear, but they undergo negligible metabolism (< 1% of the dose). Neither gabapentin nor pregabalin inhibits cytochrome P450 enzymes⁴⁰, but no studies have previously reported their role as a blocker for $\alpha 2\delta 1$ in liver cells.

Conclusions

This study introduced the serum level of a hepatic cancer stem cell marker, the $\alpha 2\delta 1$ subunit of VGCC, as a potential novel biomarker for HCC, but larger, well planned phase III studies are crucial to validate the accuracy of the serum level of the $\alpha 2\delta 1$ subunit for the diagnosis of HCC.

Our results also revealed that the serum level of annexin A2 might not be an appropriate biomarker for the diagnosis of HCC in the presence of underlying cirrhosis, as no statistically significant difference was detected between patients with HCC and those with cirrhosis, but it might play

a role in progression of chronic liver disease.

Conflict of interest statement

No potential conflicts of interest are disclosed.

References

- 1. Torre LA, Bray F, Siegel RL, Ferlay J, Lortet-Tieulent J, Jemal A. Global cancer statistics, 2012. CA Cancer J Clin. 2015; 65: 87-108.
- Ibrahim AS, Khaled HM, Mikhail NNH, Baraka H, Kamel H. Cancer incidence in Egypt: results of the national population-based cancer registry program. J Cancer Epidemiol. 2014; 2014: 437971
- Hoshida Y, Fuchs BC, Bardeesy N, Baumert TF, Chung RT. Pathogenesis and prevention of hepatitis C virus-induced hepatocellular carcinoma. J Hepatol. 2014; 61: S79-90.
- Reichl P, Mikulits W. Accuracy of novel diagnostic biomarkers for hepatocellular carcinoma: An update for clinicians (Review). Oncol Rep. 2016; 36: 613-25.
- Wang CY, Lin CF. Annexin A2: its molecular regulation and cellular expression in cancer development. Dis Markers. 2014; 2014: 308976
- Grieve AG, Moss SE, Hayes MJ. Annexin A2 at the interface of actin and membrane dynamics: a focus on its roles in endocytosis and cell polarization. Int J Cell Biol. 2012; 2012: 852430
- Madureira PA, Hill R, Miller VA, Giacomantonio C, Lee PWK, Waisman DM. Annexin A2 is a novel cellular redox regulatory protein involved in tumorigenesis. Oncotarget. 2011; 2: 1075-93.
- Cesarman GM, Guevara CA, Hajjar KA. An endothelial cell receptor for plasminogen/tissue plasminogen activator (t-PA). II. Annexin II-mediated enhancement of t-PA-dependent plasminogen activation. J Biol Chem. 1994; 269: 21198-203.
- Zhang HJ, Yao DF, Yao M, Huang H, Wu W, Yan MJ, et al. Expression characteristics and diagnostic value of annexin A2 in hepatocellular carcinoma. World J Gastroenterol. 2012; 18: 5897-904.
- Yao HX, Zhang ZQ, Xiao ZQ, Chen YH, Li C, Zhang PF, et al. Identification of metastasis associated proteins in human lung squamous carcinoma using two-dimensional difference gel electrophoresis and laser capture microdissection. Lung Cancer. 2009; 65: 41-8.
- Shetty PK, Thamake SI, Biswas S, Johansson SL, Vishwanatha JK. Reciprocal regulation of annexin A2 and EGFR with Her-2 in Her-2 negative and herceptin-resistant breast cancer. PLoS One. 2012; 7: e44299
- Zhang Q, Ye ZY, Yang Q, He XJ, Wang HJ, Zhao ZS. Upregulated expression of annexin II is a prognostic marker for patients with gastric cancer. World J Surg Oncol. 2012; 10: 103
- Yang T, Peng H, Wang J, Yang J, Nice EC, Xie K, et al. Prognostic and diagnostic significance of annexin A2 in colorectal cancer. Color Dis. 2013; 15: e373-81.
- 14. Spijkers-Hagelstein JAP, Pinhanços SM, Schneider P, Pieters R,

Stam RW. Src kinase-induced phosphorylation of annexin A2 mediates glucocorticoid resistance in MLL-rearranged infant acute lymphoblastic leukemia. Leukemia. 2013; 27: 1063-71.

- Menell JS, Cesarman GM, Jacovina AT, McLaughlin MA, Lev EA, Hajjar KA. Annexin II and bleeding in acute promyelocytic leukemia. N Engl J Med. 1999; 340: 994-1004.
- Xu XH, Pan W, Kang LH, Feng H, Song YQ. Association of annexin A2 with cancer development (Review). Oncol Rep. 2015; 33: 2121-8.
- Waters KM, Stenoien DL, Sowa MB, Von Neubeck C, Chrisler WB, Tan R, et al. Annexin A2 modulates radiation-sensitive transcriptional programming and cell fate. Radiat Res. 2012; 179: 53-61.
- Swisher JFA, Khatri U, Feldman GM. Annexin A2 is a soluble mediator of macrophage activation. J Leukoc Biol. 2007; 82: 1174-84.
- 19. Catterall WA, Leal K, Nanou E. Calcium channels and short-term synaptic plasticity. J Biol Chem. 2013; 288: 10742-9.
- 20. Davies A, Kadurin I, Alvarez-Laviada A, Douglas L, Nieto-Rostro M, Bauer CS, et al. The $\alpha 2\delta$ subunits of voltage-gated calcium channels form GPI-anchored proteins, a posttranslational modification essential for function. Proc Natl Acad Sci USA. 2010; 107: 1654-9.
- Davies A, Hendrich J, Van Minh AT, Wratten J, Douglas L, Dolphin AC. Functional biology of the α2δ subunits of voltagegated calcium channels. Trends Pharmacol Sci. 2007; 28: 220-8.
- 22. Zhao W, Wang LM, Han HB, Jin KM, Lin N, Guo T, et al. 1B50-1, a mAb raised against recurrent tumor cells, targets liver tumorinitiating cells by binding to the calcium channel $\alpha 2\delta 1$ subunit. Cancer Cell. 2013; 23: 541-56.
- García K, Nabhani T, García J. The calcium channel α2δ1 subunit is involved in extracellular signalling. J Physiol. 2008; 586: 727-38.
- Bruix J, Sherman M. Management of hepatocellular carcinoma: an update. Hepatology. 2011; 53: 1020-2.
- El-Serag HB, Marrero JA, Rudolph L, Reddy KR. Diagnosis and treatment of hepatocellular carcinoma. Gastroenterology. 2008; 134: 1752-63.
- 26. Tangkijvanich P, Anukulkarnkusol N, Suwangool P, Lertmaharit S, Hanvivatvong O, Kullavanijaya P, et al. Clinical characteristics and prognosis of hepatocellular carcinoma: analysis based on serum alpha-fetoprotein levels. J Clin Gastroenterol. 2000; 31: 302-8.
- Liu ZK, Ling Q, Wang JG, Xie HY, Xu X, Zheng SS. Annexin A2 is not a good biomarker for hepatocellular carcinoma in cirrhosis. Oncol Lett. 2013; 6: 125-9.
- El-Abd N, Fawzy A, Elbaz T, Hamdy S. Evaluation of annexin A2 and as potential biomarkers for hepatocellular carcinoma. Tumor Biol. 2016; 37: 211-6.
- Ibrahim AM, Hashem ME, Mostafa EF, Refaey MM, Hamed EF, Ibrahim I, et al. Annexin A2 versus Afp as an efficient diagnostic serum marker for hepatocellular carcinoma. J Gastroenterol Hepatol Res. 2013; 2: 780-5.
- Shaker MK, Fattah HIA, Sabbour GS, Montasser IF, Abdelhakam SM, El Hadidy E, et al. Annexin A2 as a biomarker for

Amhimmid Badr et al. $\alpha 2\delta 1$ subunit as a novel biomarker for HCC

hepatocellular carcinoma in Egyptian patients. World J Hepatol. 2017; 9: 469-76.

- Mohammad HS, Kurokohchi K, Yoneyama H, Tokuda M, Morishita A, Jian G, et al. Annexin A2 expression and phosphorylation are up-regulated in hepatocellular carcinoma. Int J Oncol. 2008; 33: 1157-63.
- 32. Zhang LJ, Peng X, Zhang ZQ, Feng YL, Jia XF, Shi YX, et al. Subcellular proteome analysis unraveled annexin A2 related to immune liver fibrosis. J Cell Biochem. 2010; 110: 219-28.
- Elgezawy E, Khalaf M, Eldeen M, Abdelbaky L, Eldeek S. Expression of circulating annexin A2 in hepatic diseases and hepatocellular carcinoma. Ann Oncol. 2015; 26: iv6
- Buchanan PJ, McCloskey KD. CaV channels and cancer: canonical functions indicate benefits of repurposed drugs as cancer therapeutics. Eur Biophys J. 2016; 45: 621-33.
- Wang CY, Lai MD, Phan NN, Sun ZD, Lin YC. Meta-analysis of public microarray datasets reveals voltage-gated calcium gene signatures in clinical cancer patients. PLoS One. 2015; 10: e0125766
- Hanahan D, Weinberg RA. The hallmarks of cancer. Cell. 2000; 100: 57-70.

- Zamponi GW, Striessnig J, Koschak A, Dolphin AC. The physiology, pathology, and pharmacology of voltage-gated calcium channels and their future therapeutic potential. Pharmacol Rev. 2015; 67: 821-70.
- Nio K, Yamashita T, Kaneko S. The evolving concept of liver cancer stem cells. Mol Cancer. 2017; 16: 4
- Taylor CP, Angelotti T, Fauman E. Pharmacology and mechanism of action of pregabalin: the calcium channel α2-δ (alpha2-delta) subunit as a target for antiepileptic drug discovery. Epilepsy Res. 2007; 73: 137-50.
- Bockbrader HN, Wesche D, Miller R, Chapel S, Janiczek N, Burger P. A comparison of the pharmacokinetics and pharmacodynamics of pregabalin and gabapentin. Clin Pharmacokinet. 2010; 49: 661-9.

Cite this article as: Amhimmid Badr S, Waheeb Fahmi M, Mahmoud Nomir M, Mohammad El-Shishtawy M. Calcium channel α2δ1 subunit as a novel biomarker for diagnosis of hepatocellular carcinoma. Cancer Biol Med. 2018; 15: 52-60. doi: 10.20892/j.issn.2095-3941.2017.0167